AIUM Image Library: Fetal Echocardiography

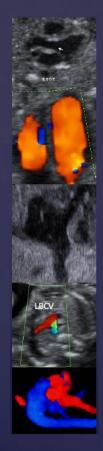

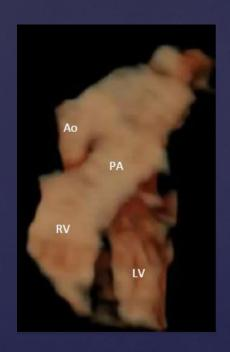

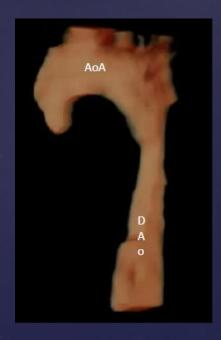

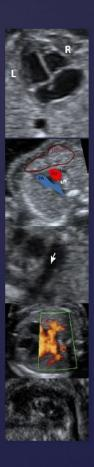

Second Trimester Cardiac Apex Position

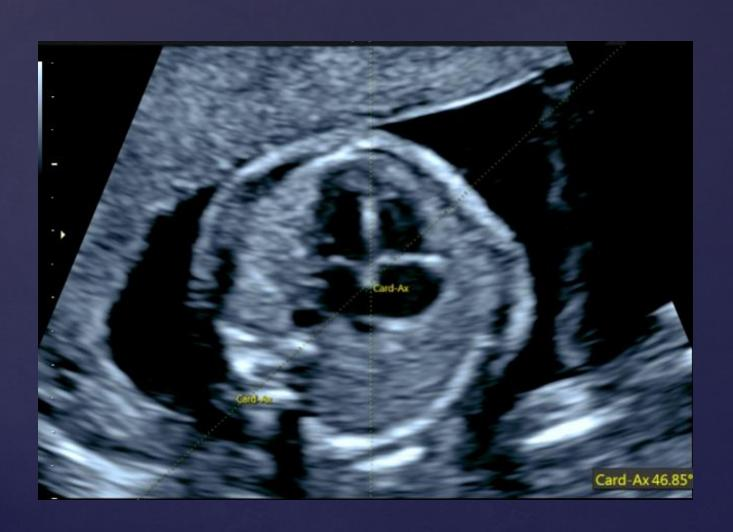

Second Trimester Situs: Breech Presentation

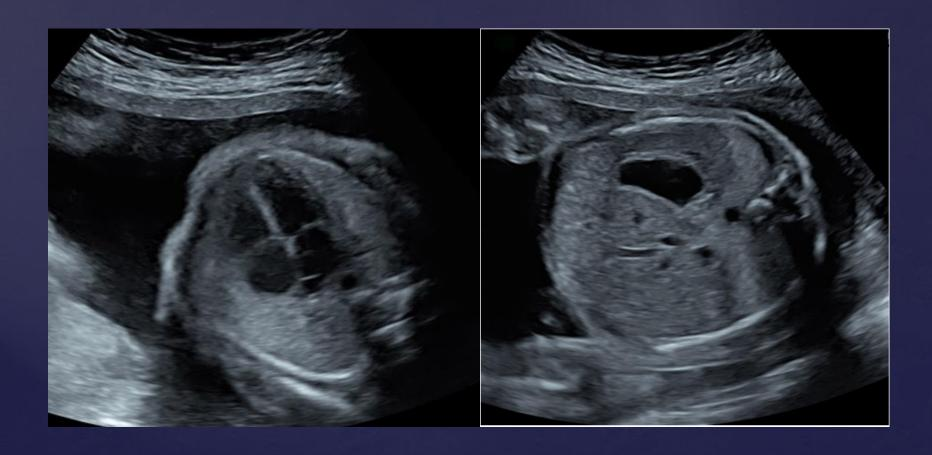

Second Trimester Situs: Cephalic Presentation

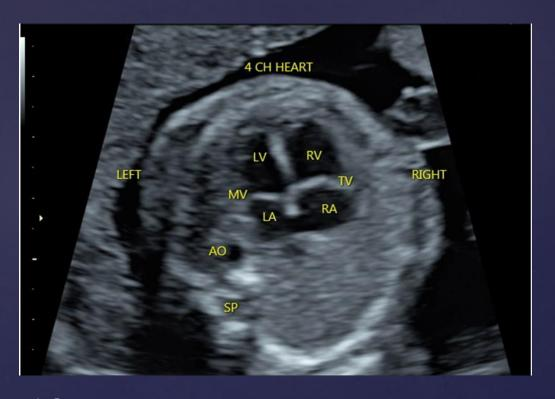

AO = aorta LA = left atrium LV = left ventricle MV = mitral valve RA = right atrium RV = right ventricle SP = spine TV = tricuspid valve

Second Trimester M-Mode

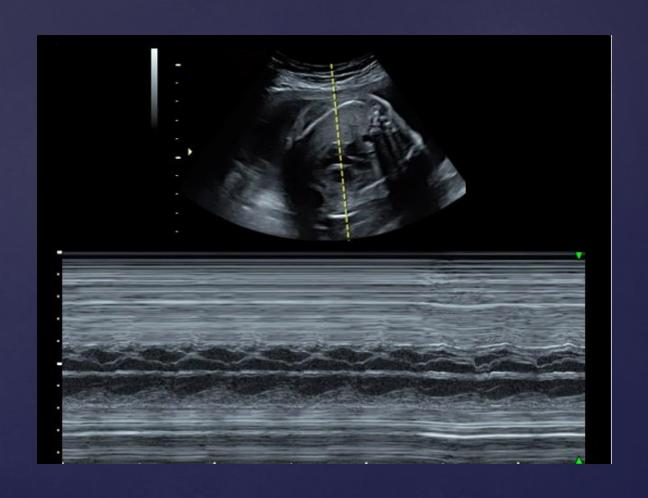

Second Trimester Left Ventricular Outflow Tract (LVOT)

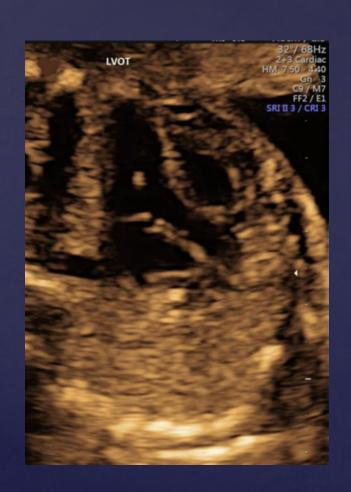

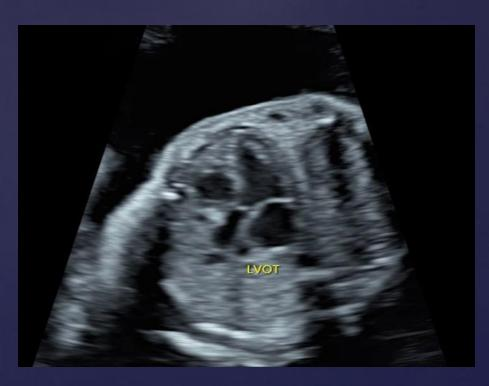

Second trimester Right Ventricular Outflow Tract (RVOT)

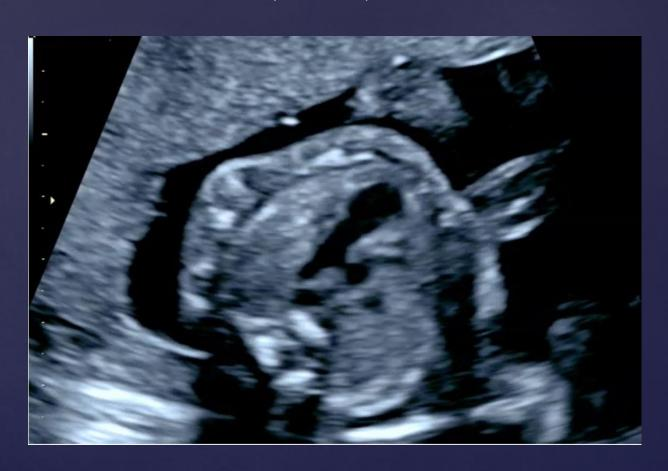

Second trimester Right Ventricular Outflow Tract

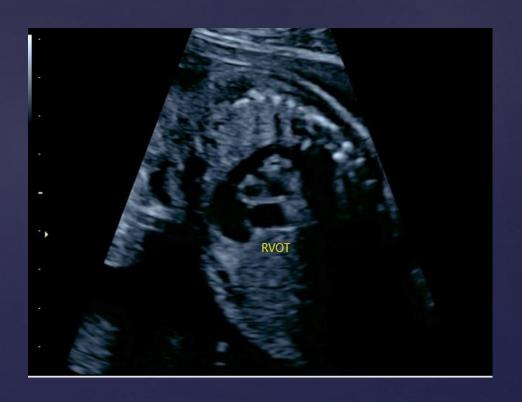

RVOT = right ventricular outflow tract

Second trimester Outflow Tracts: Short Axis View

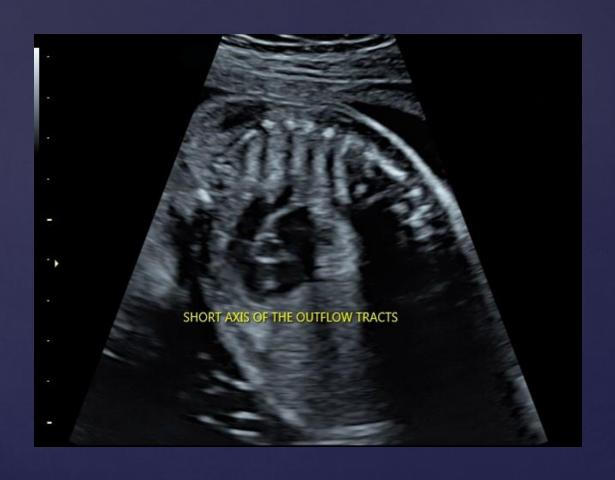

Second Trimester 3 Vessel Views

Ductal Arch View

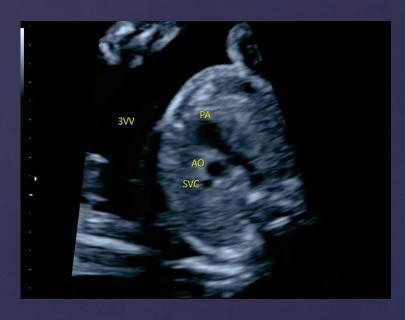

AO = aorta
PA = pulmonary artery
SVC = superior vena cava
LPA = left pulmonary artery
RPA = right pulmonary artery

3 Vessel & Trachea View

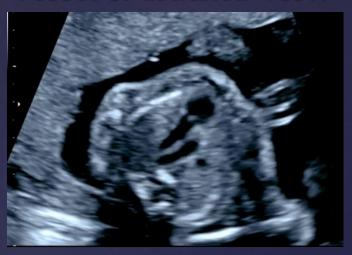

3 Vessel View

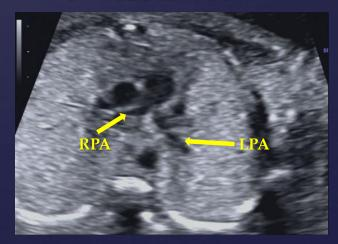

Second Trimester 3 Vessel & Trachea (3VT) View

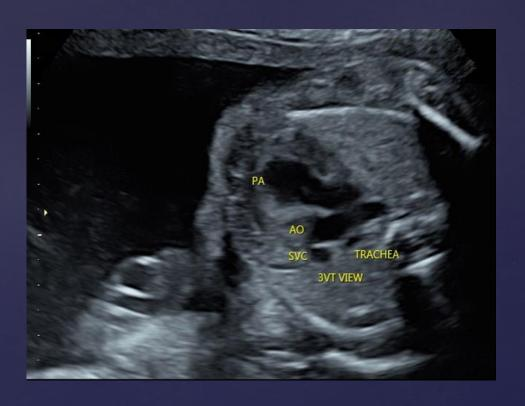

PA = pulmonary artery AO = aorta SVC = superior vena cava

Third Trimester 3 Vessel & Trachea (3VT) View

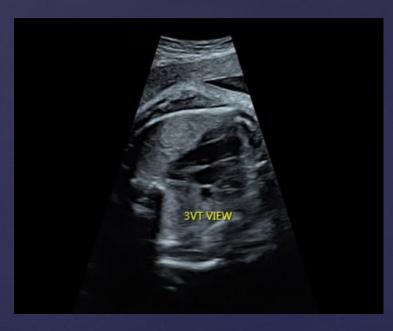

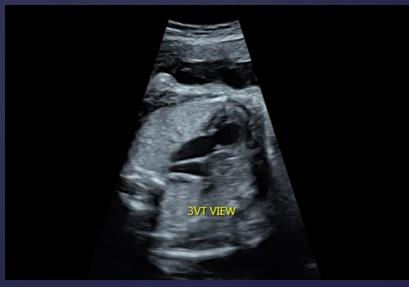

Second Trimester Pulmonary Veins (PV)

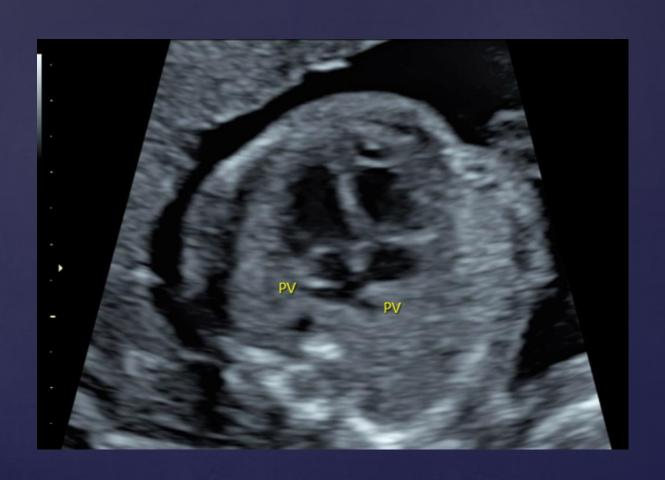

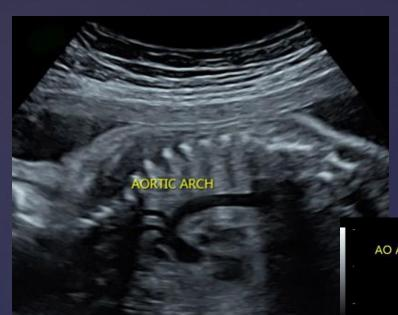

Second Trimester Aortic Arch

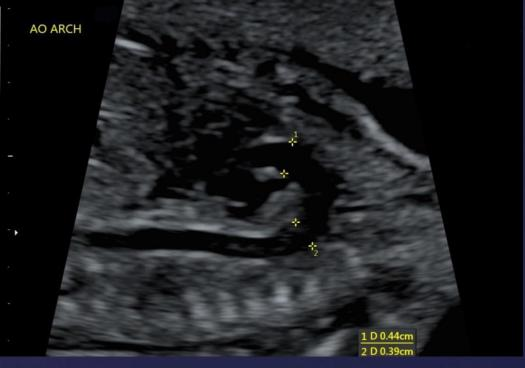

Second Trimester Ductal Arch

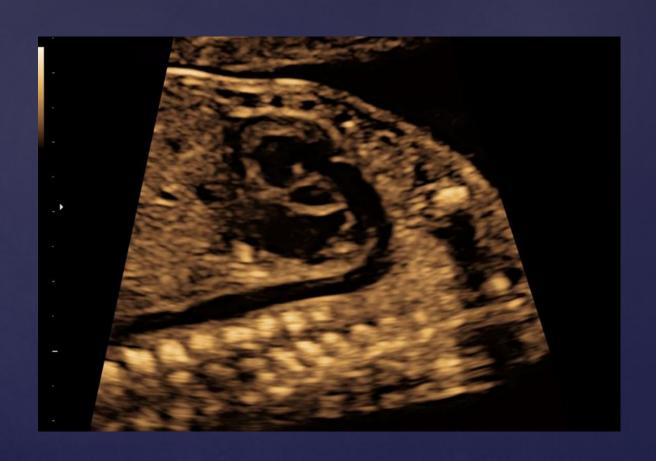

Second Trimester Ventricles: Short Axis View

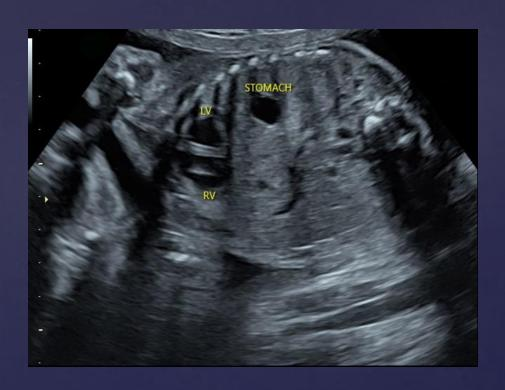

LV = left ventricle RV = right ventricle

Second Trimester Superior & Inferior Vena Cava

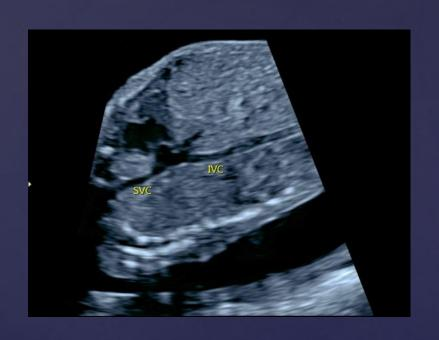

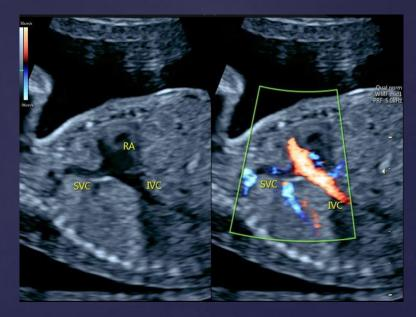

IVC = inferior vena cavaRA = right atriumSVC = superior vena cava

SVC/IVC -5km/s

Second Trimester Color Doppler

IVC = inferior vena cava
SVC = superior vena cava

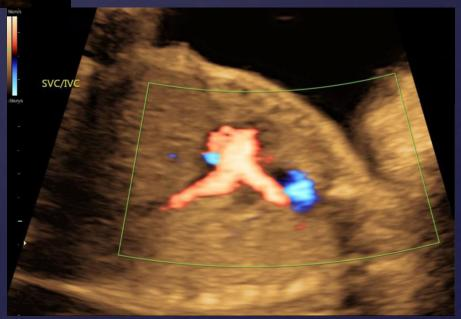

Third Trimester Pulmonary Veins

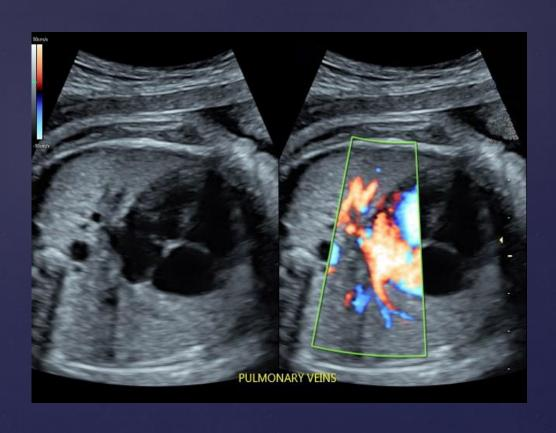

Second Trimester Foramen Ovale

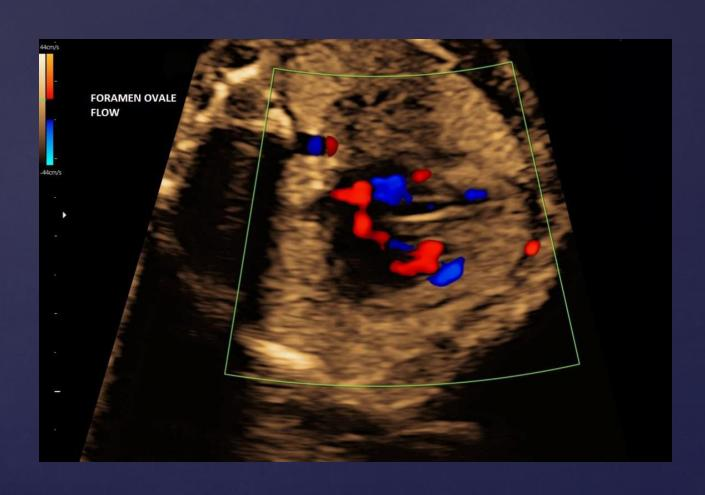

Second Trimester Foramen Ovale

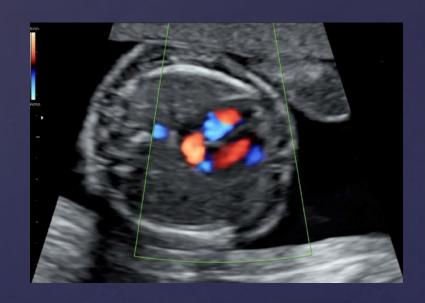

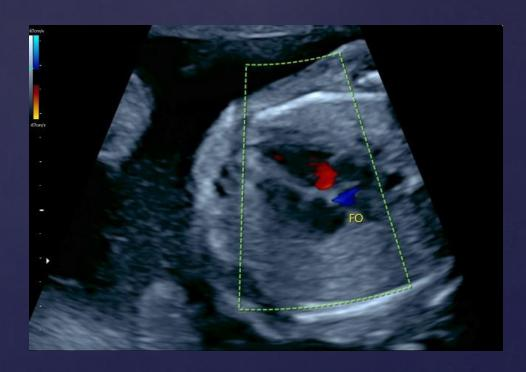

Second Trimester Atrioventricular Valves: Color Doppler

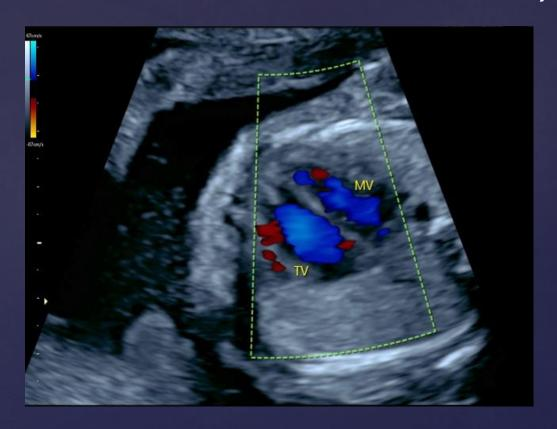

MV = mitral valve TV = tricuspid valve

Second Trimester Interventricular Septum

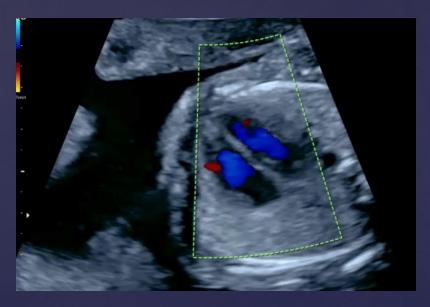

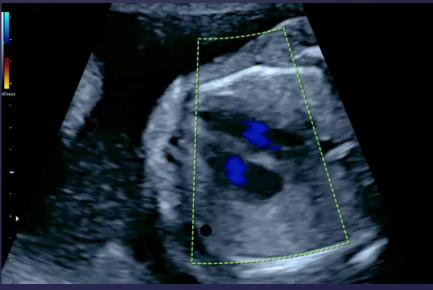

Second Trimester Semilunar Valves: Color Doppler

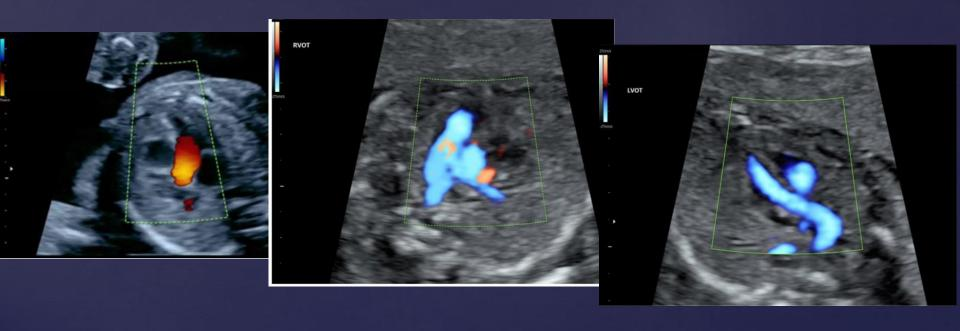

LVOT = left ventricular outflow tract RVOT = right ventricular outflow tract

Second Trimester Branching of the Pulmonary Arteries

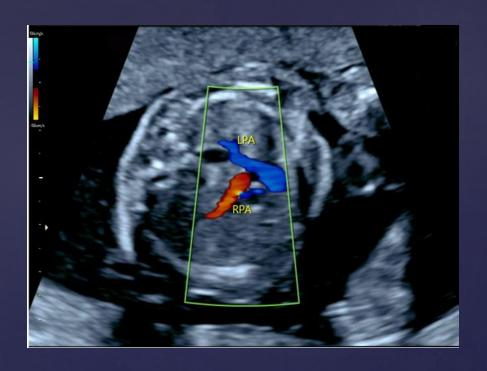

LPA = left pulmonary artery RPA = right pulmonary artery

Second Trimester Ductal Arch

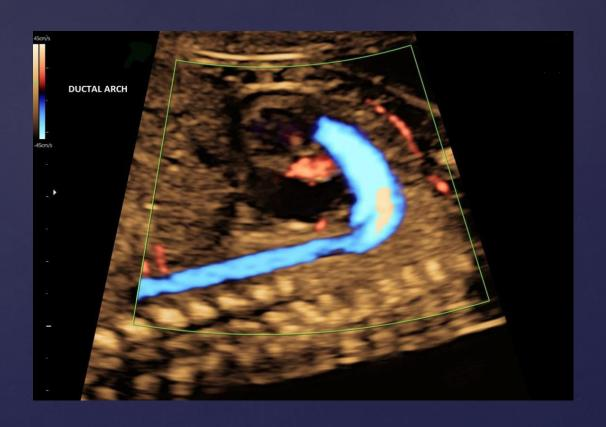

Second Trimester Aortic Arch

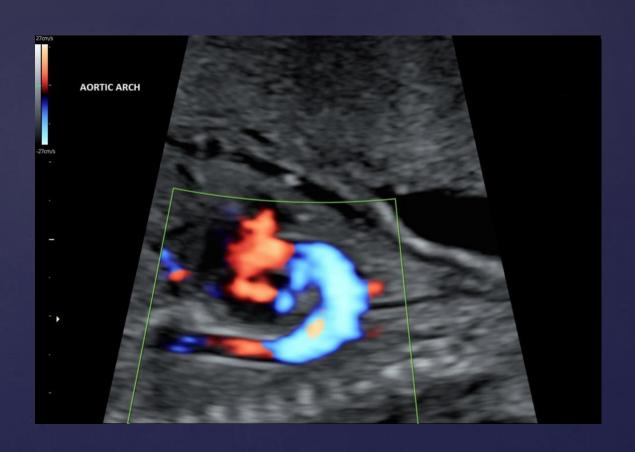

23week gestation Atrioventricular valves: *Pulsed Doppler*

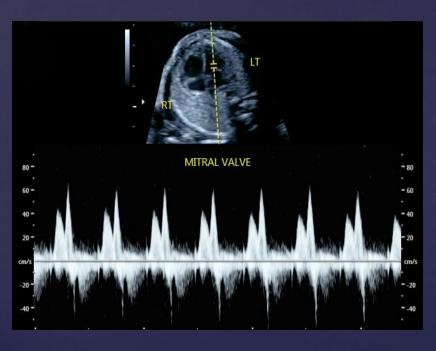

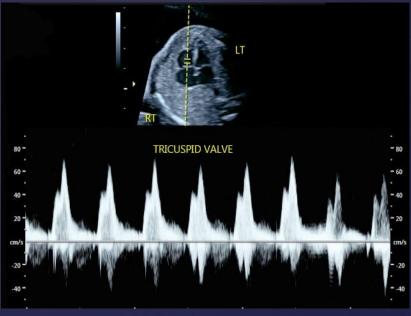

Second Trimester Pulmonary Valve: Pulsed Doppler

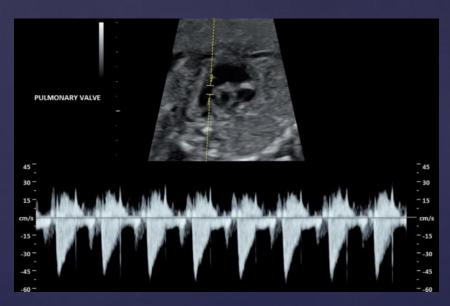

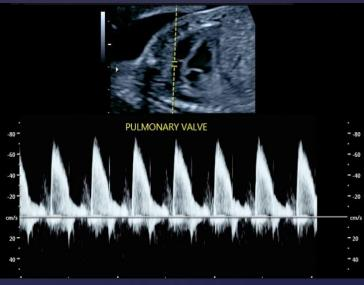

Second Trimester
Aortic Valve: Pulsed Doppler

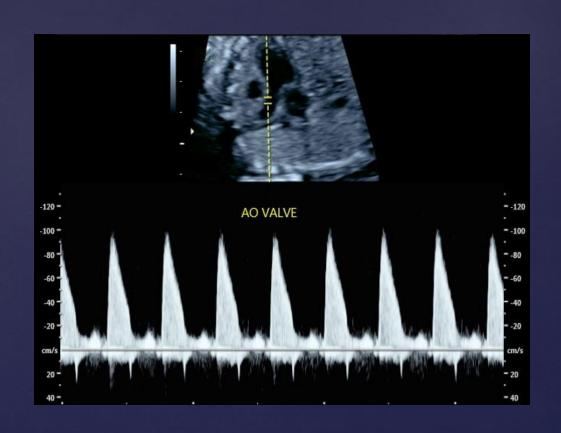

Second Trimester Ductus Venosus: Pulsed Doppler

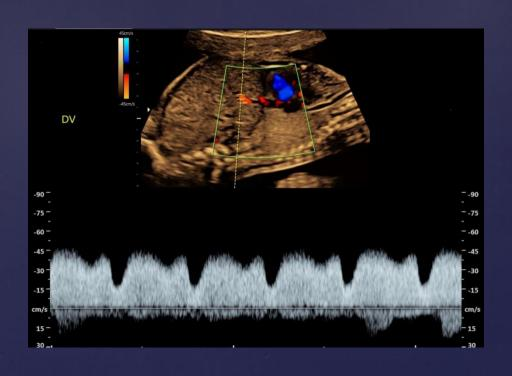

Second Trimester Aortic Annulus Measurement in Systole

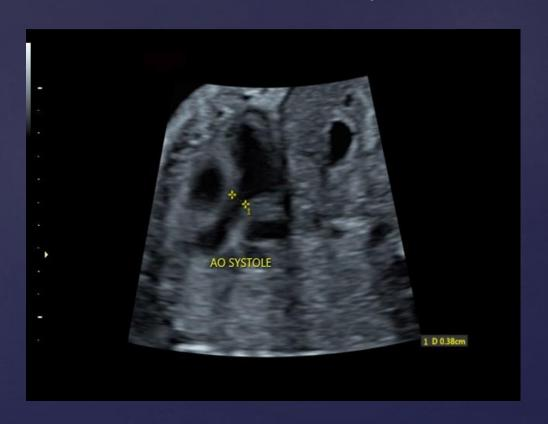

AO = aorta

Second Trimester Pulmonary Artery Measurement in Systole

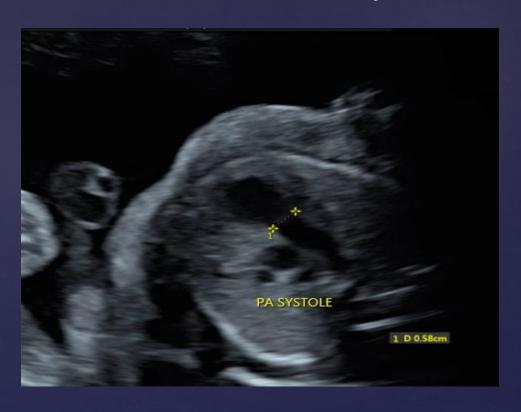

PA = pulmonary artery

Second Trimester Atrioventricular Valve Annulus:

Measurement in Diastole

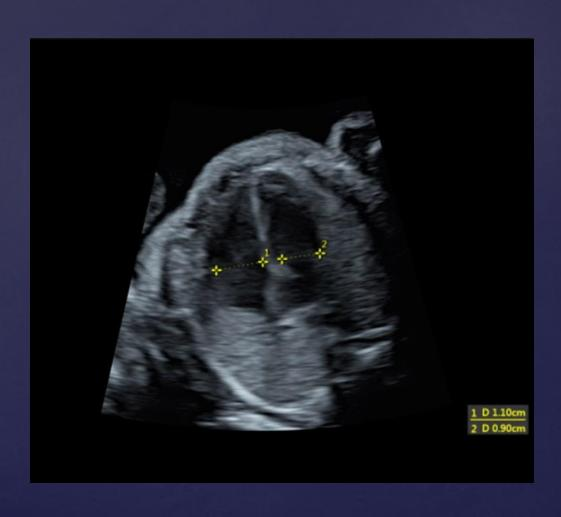

Second Trimester Ventricular Lengths

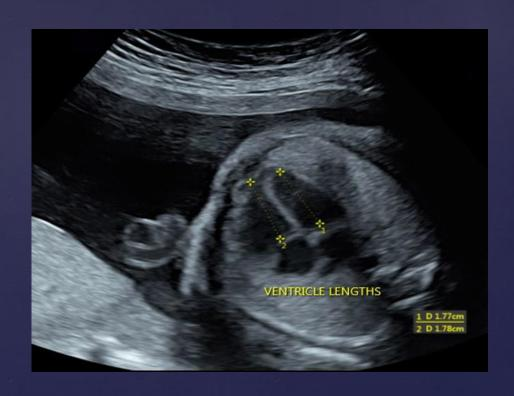

Second Trimester Aortic Arch, Isthmus, Ductus Arteriosus Diameter Measurements

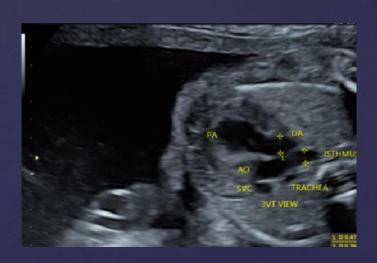

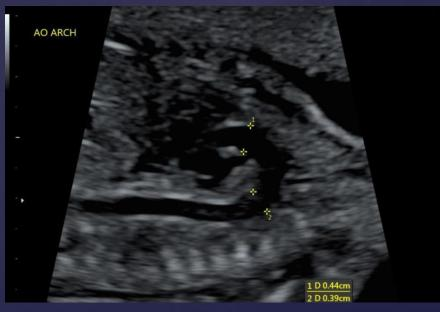

Second Trimester Main Pulmonary Artery Diameter Measurement

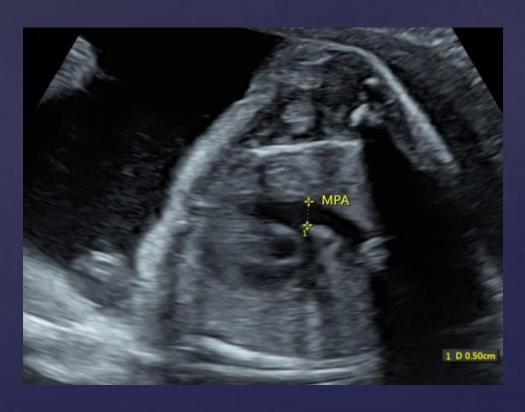

MPA = main pulmonary artery

Third Trimester Ventricular Diameters

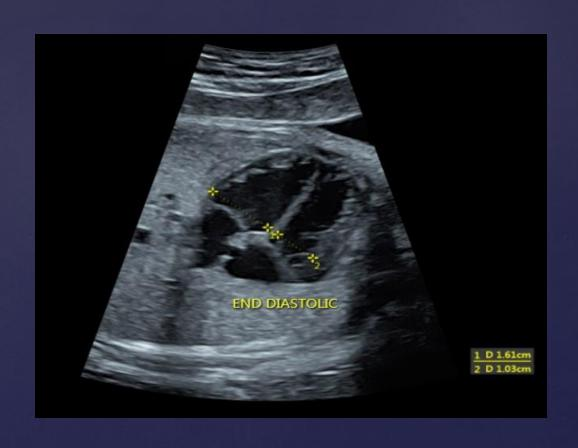

Second Trimester Ventricular Free Wall Thickness

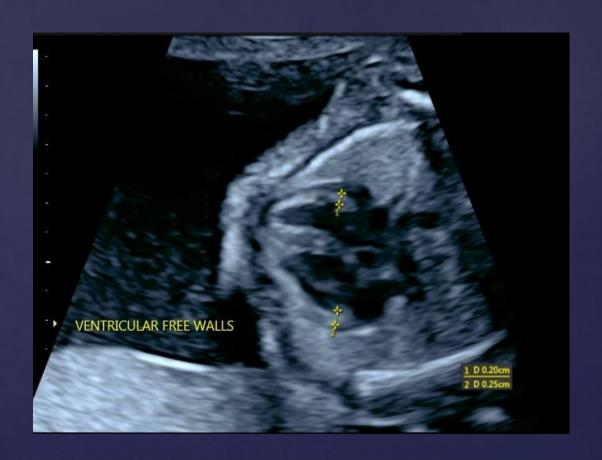

Second Trimester Interventricular Septum Thickness

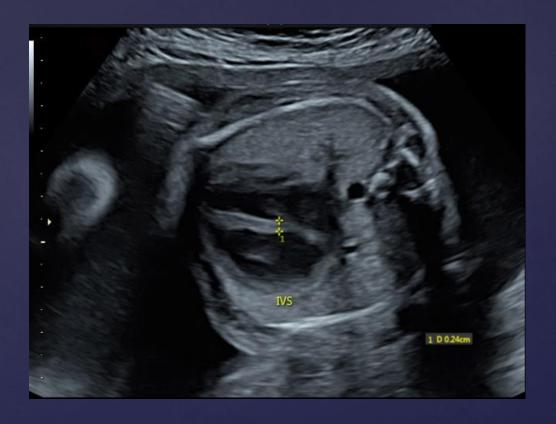

IVS = interventricular septum

Third Trimester Cardiothoracic Ratio

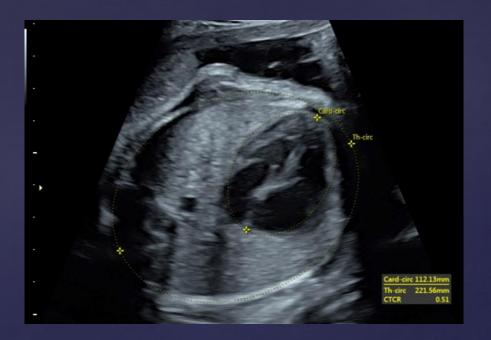

Card-circ = cardiac circumference Th-circ = thoracic circumference

Third Trimester Systolic Dimensions of the Ventricles

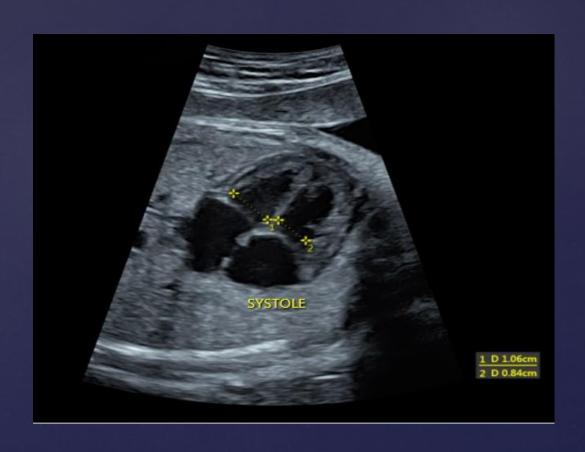

Second Trimester Transverse Dimensions of the Atria

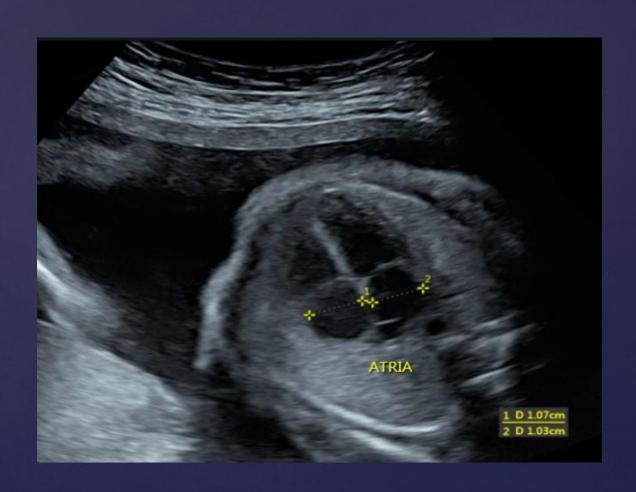

Third Trimester Foramen Ovale

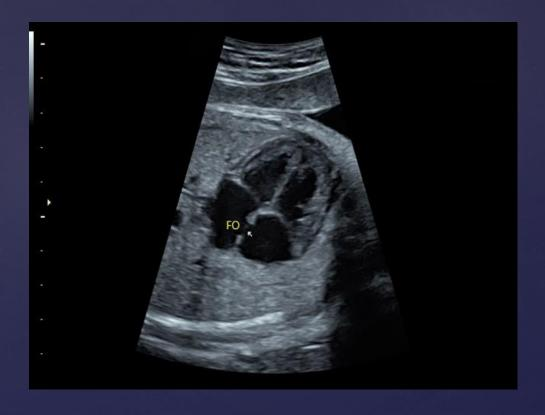

FO = foramen ovale

Third Trimester Location for Measurement of Branch Pulmonary Arteries

