AIUM Image Library: Abdomen &/or Retroperitoneum

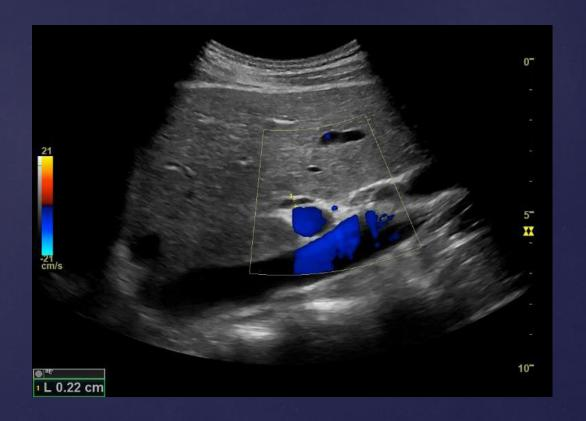

Longitudinal Liver Measurement

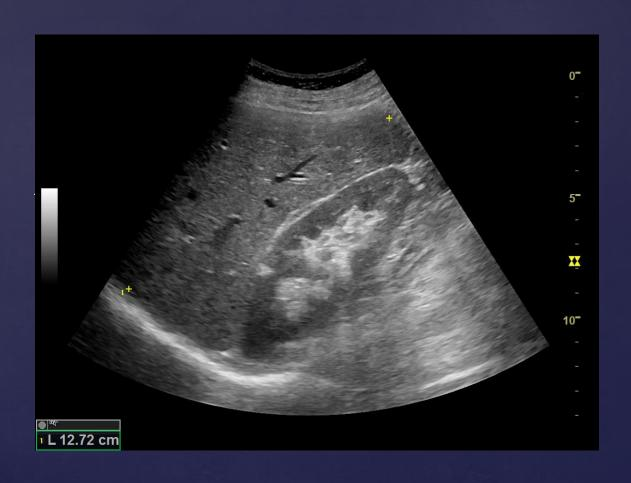

Comparison Liver/Right Kidney

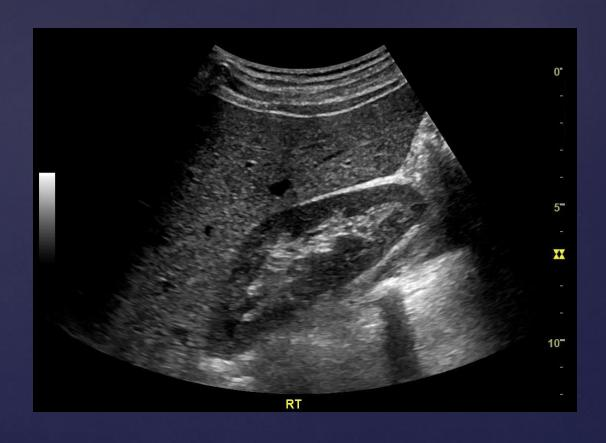

Hepatic Veins and IVC

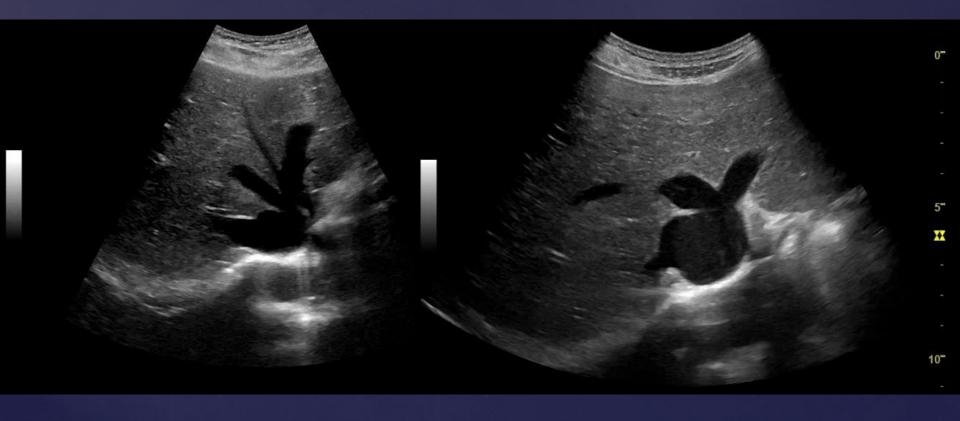

Main Portal Vein

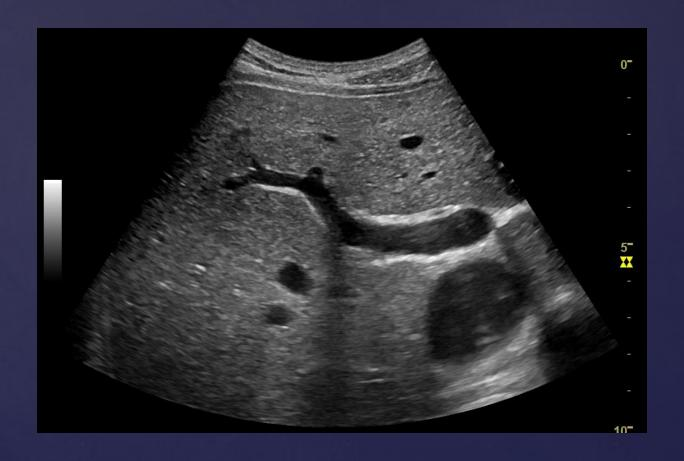

Branches Portal Vein

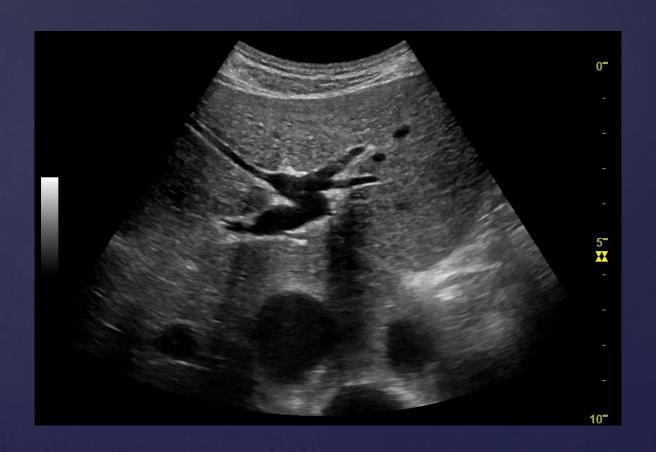

Right Lobe and Diaphragm

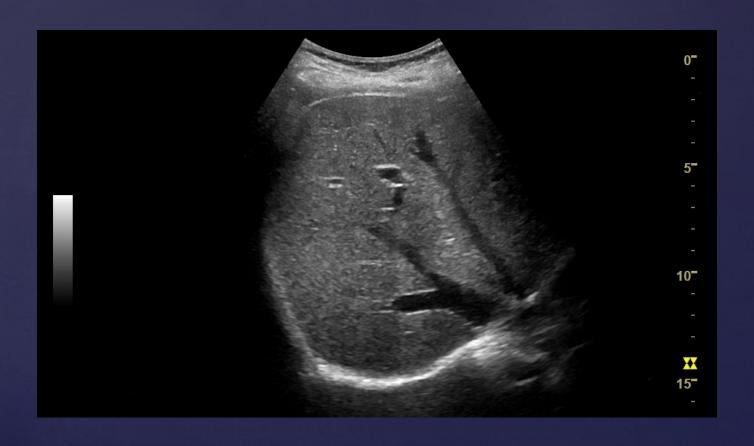

Left Lobe

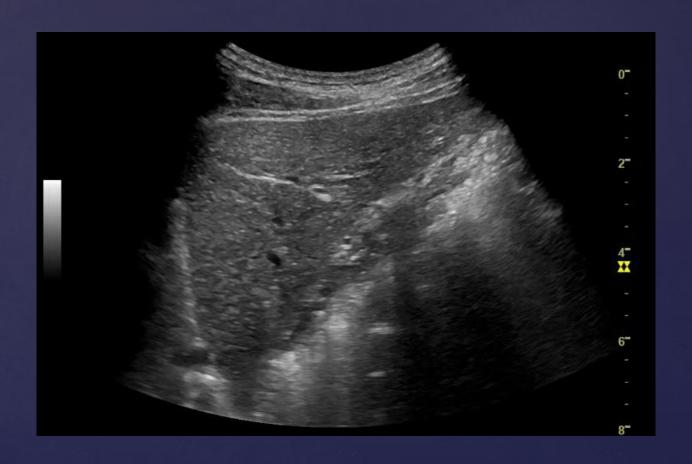

Longitudinal Caudate Lobe

Transverse Caudate Lobe

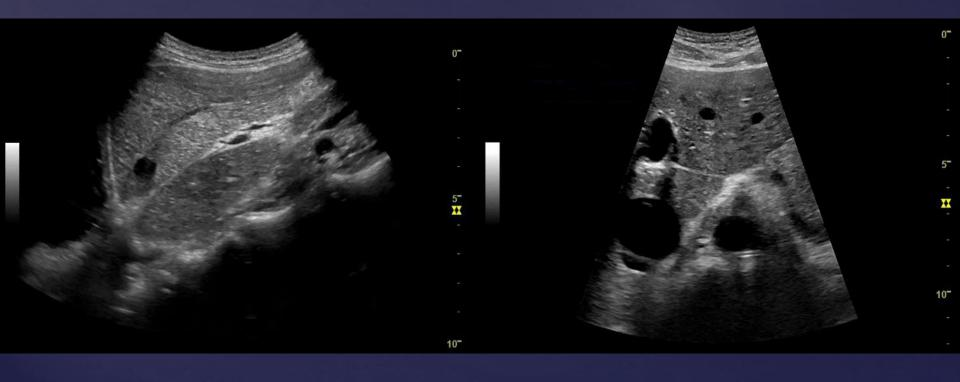

Right Hemidiaphragm

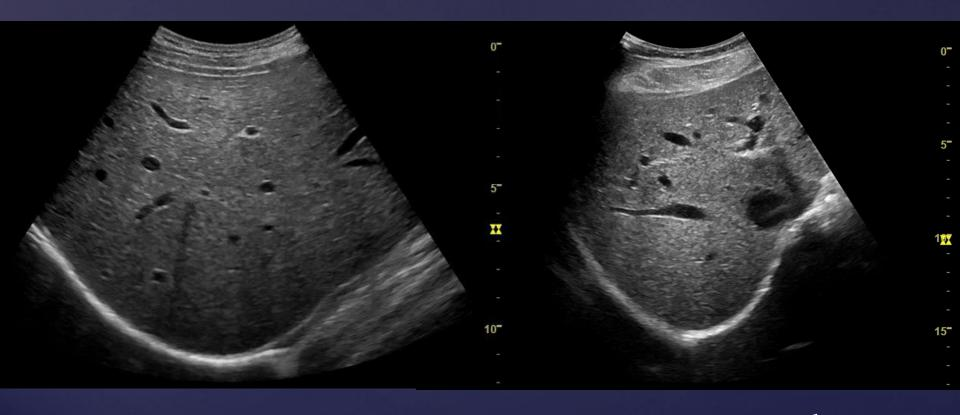

Right Lobe

Liver and Intrahepatic Vessels

Longitudinal Gallbladder

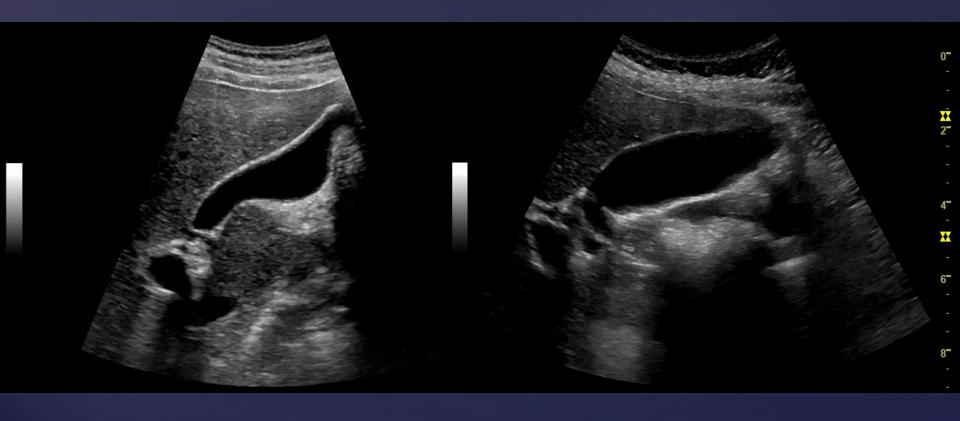

Transverse Gallbladder

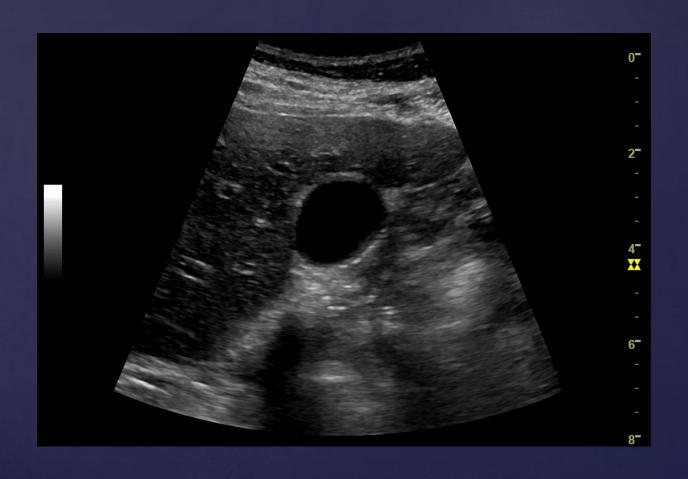

Transverse Gallbladder Thickness

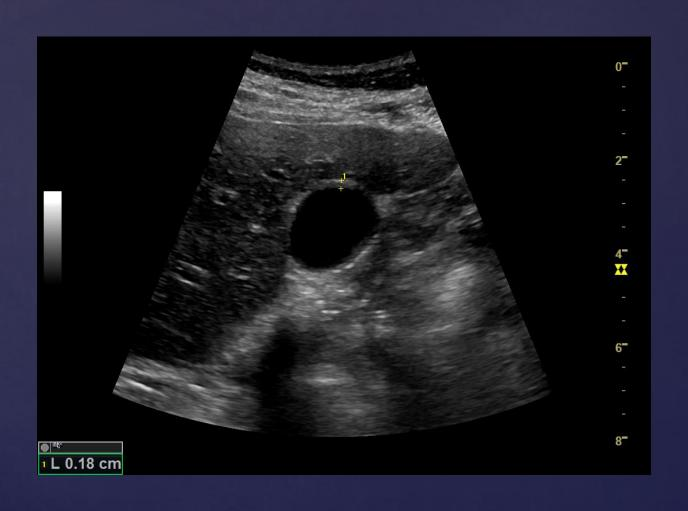

Differentiate HA and PV from Bile Ducts

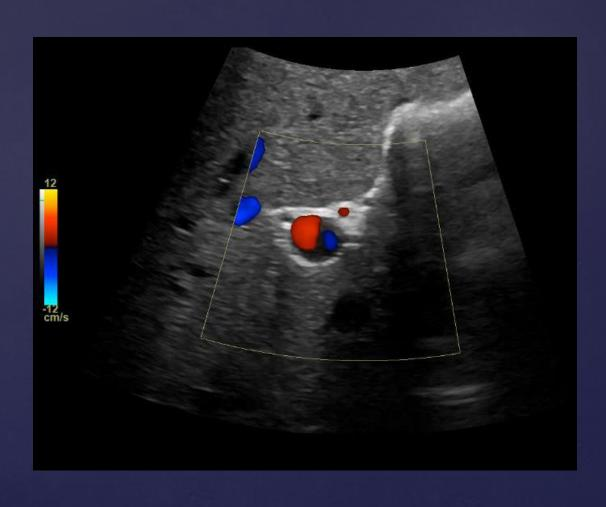

Measurement CBD

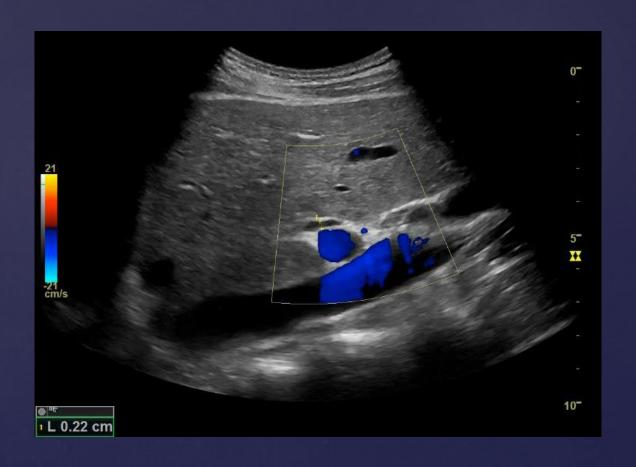

CBD at the Head of the Pancreas

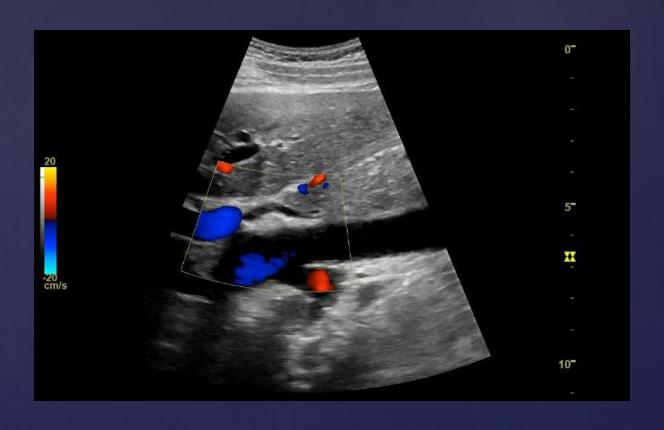

Pancreas -Head / Body

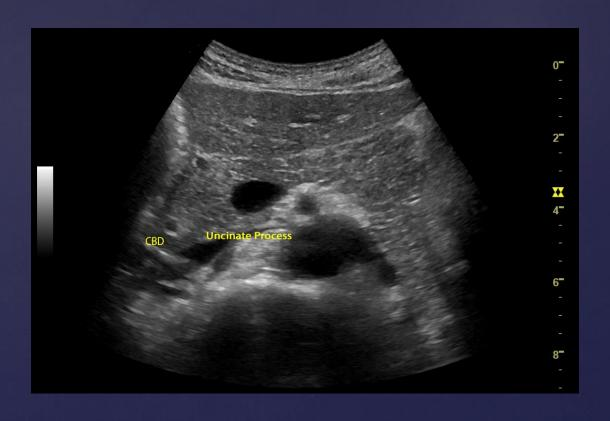

Pancreas -Body / Tail

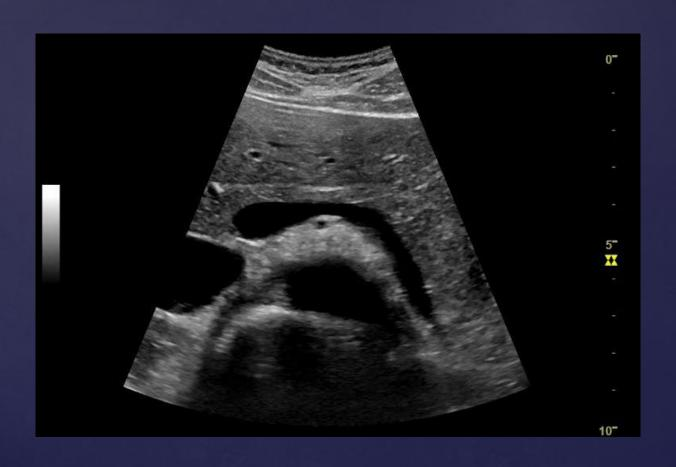

Pancreas - CBD

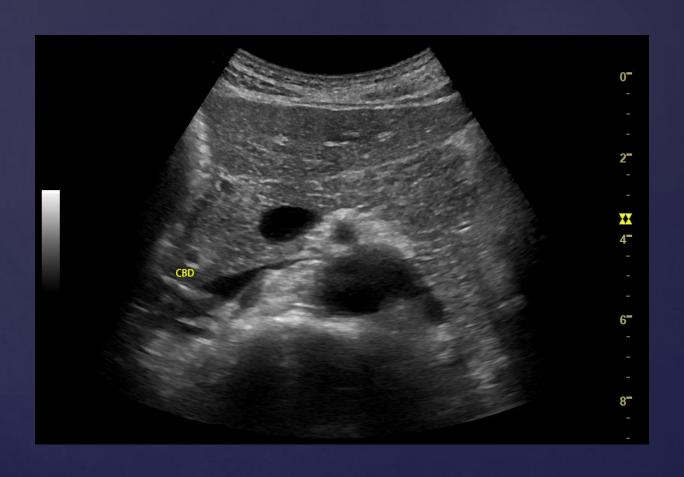

Longitudinal Spleen

Transverse Spleen

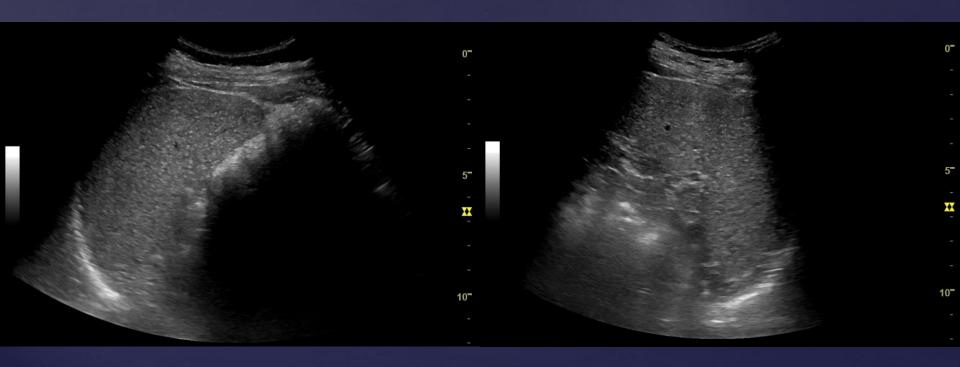

Longitudinal Spleen Length

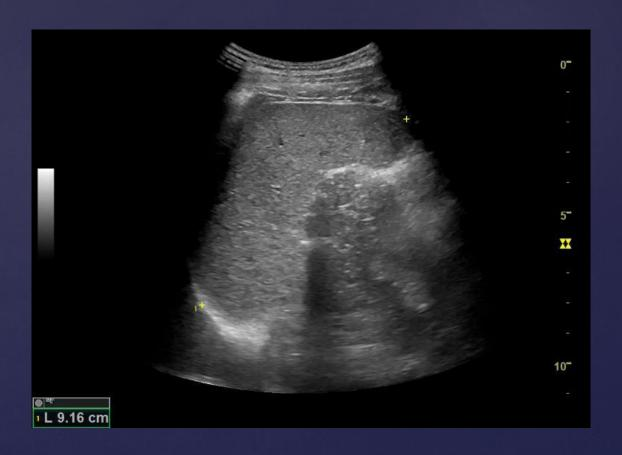

Comparison Left Kidney/Spleen

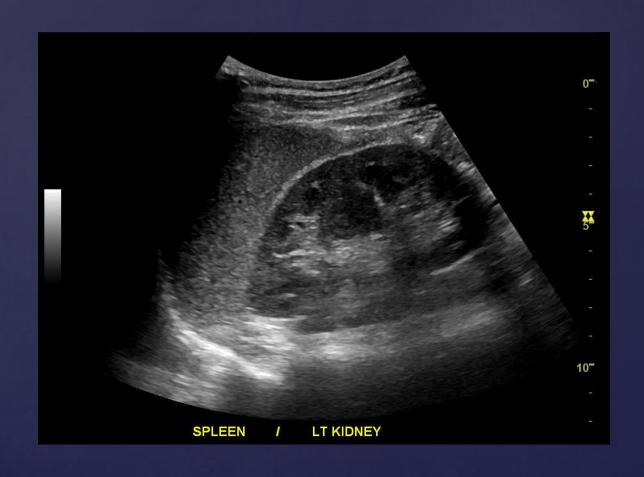

Hemidiaphragm Spleen

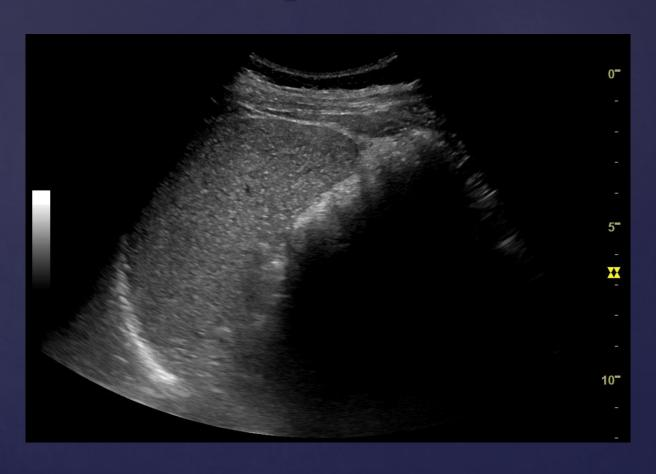

Long-axis Right Kidney

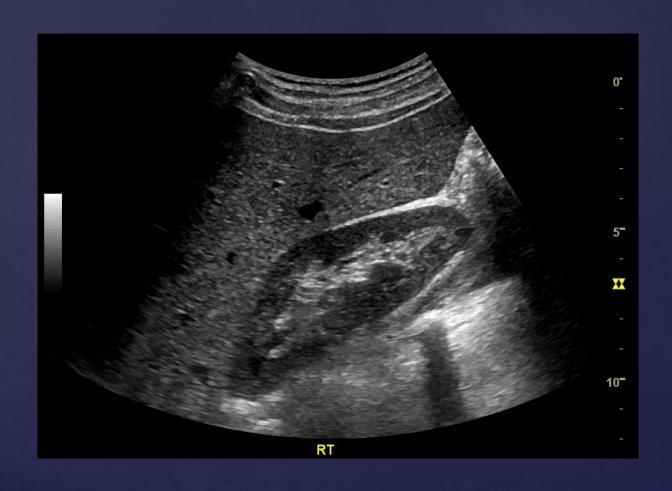

Transverse Right Kidney

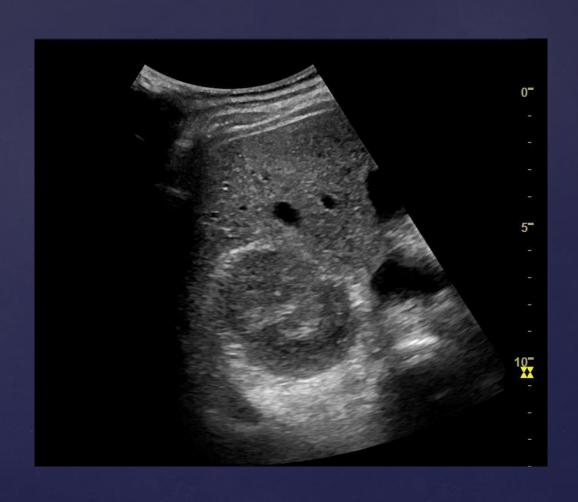

Renal Length

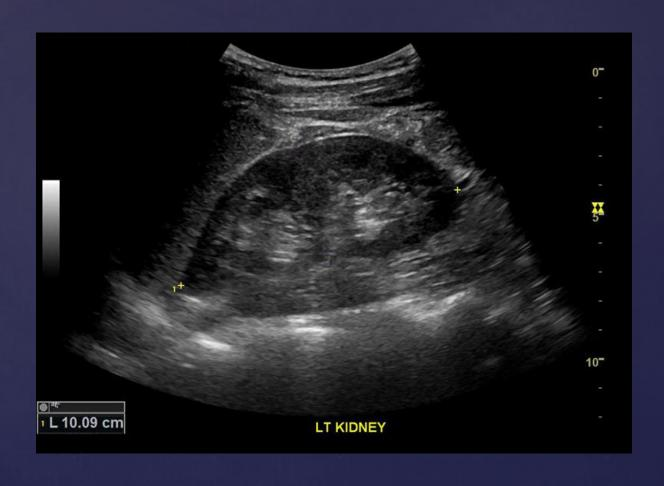

Comparison View

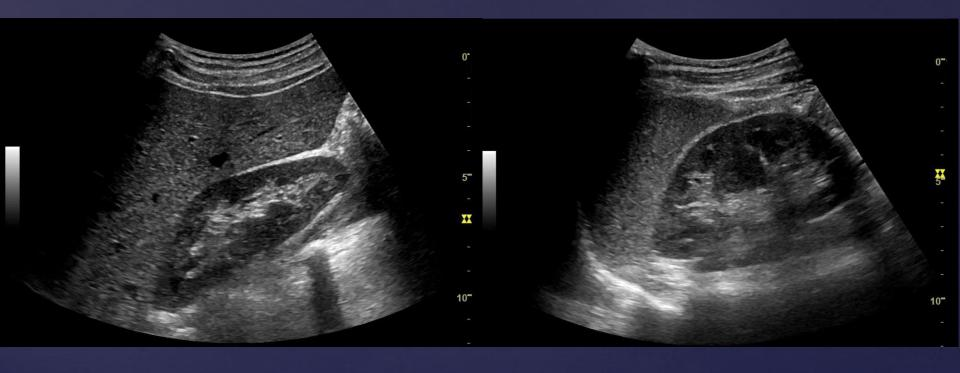

Liver / Right Kidney Spleen / Left Kidney

Renal Cortical Thickness

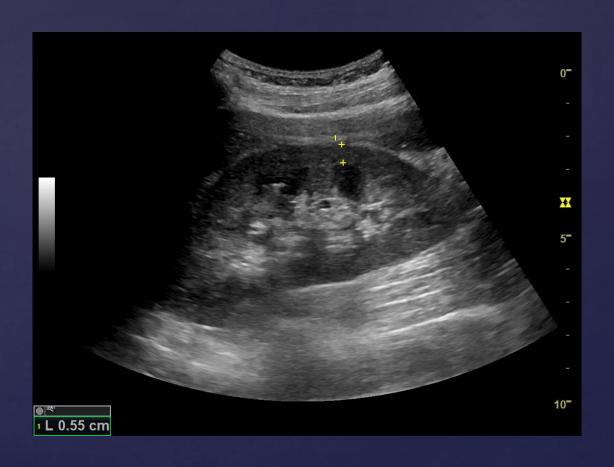

Renal Pelvis, Cortex and Sinus

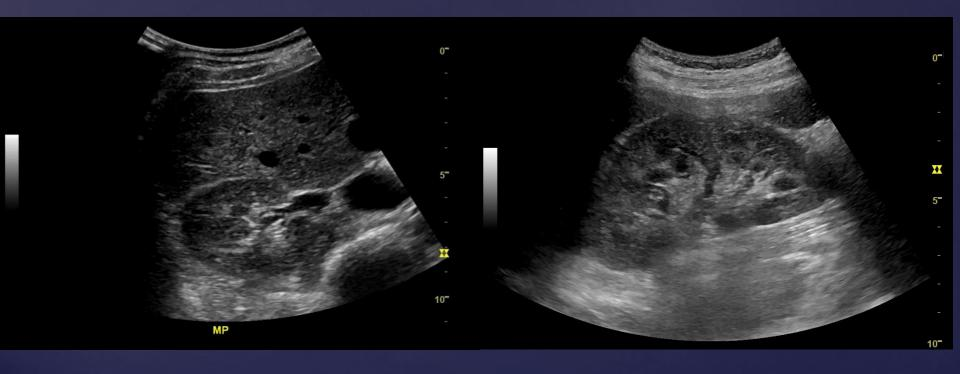

Transverse Bladder

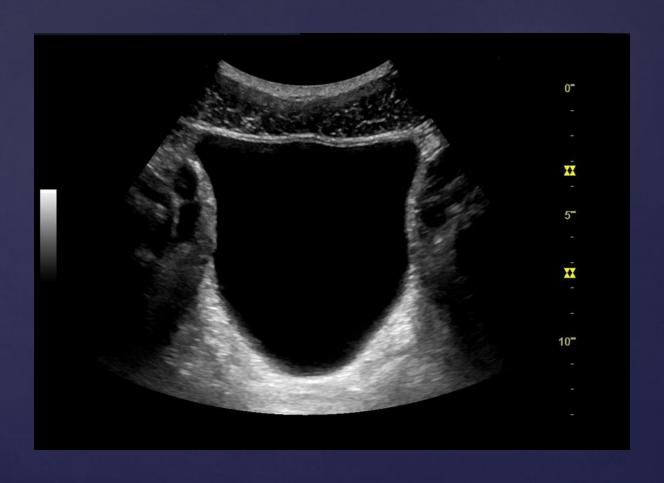

Longitudinal Distended Urinary Bladder

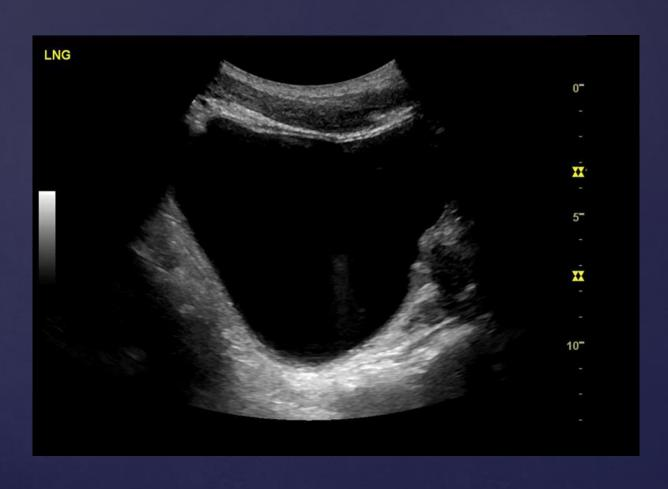

Urinary Bladder Wall

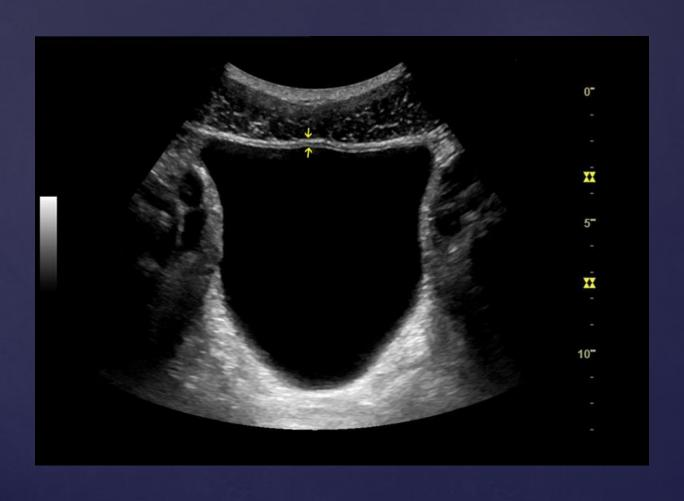

Left Ureteral Jet with Color Flow

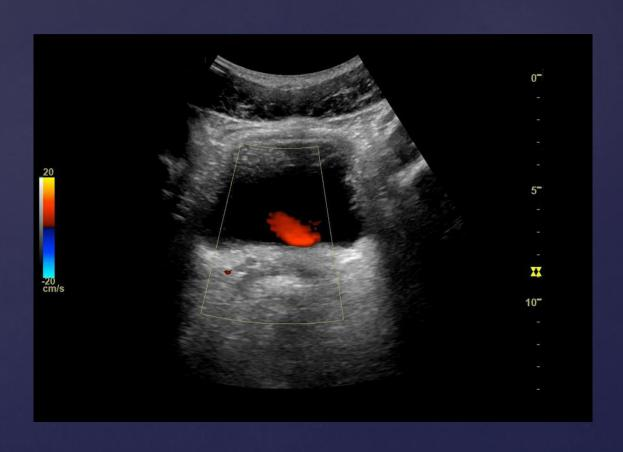

Postvoid Residual

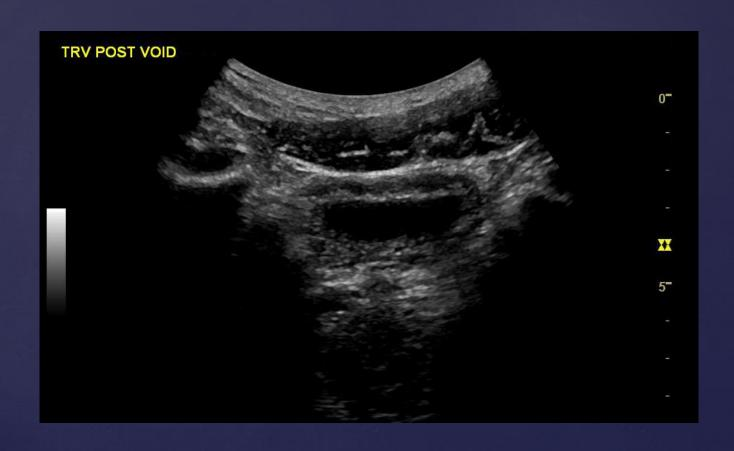

Representative Images of Aorta

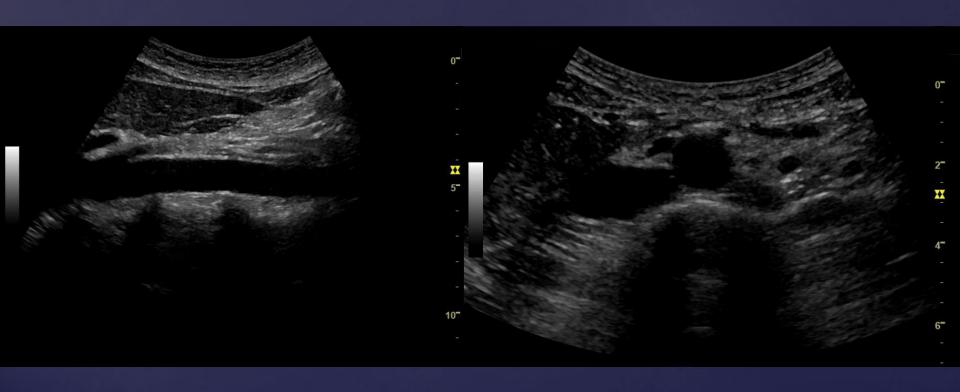

Representative Images of IVC

